Spinal Cord Section #1

Label the drawing by writing the terms in the appropriate space.



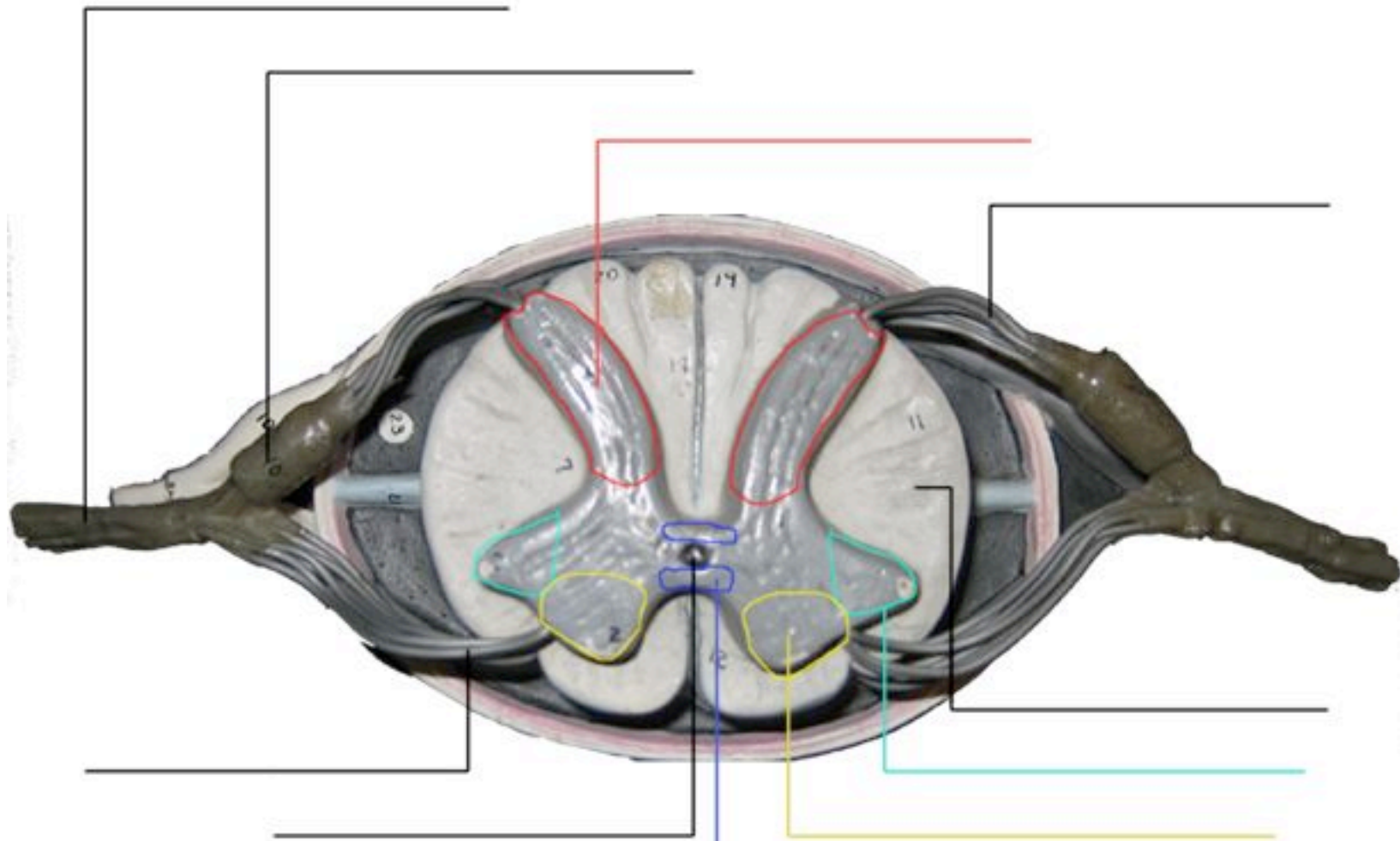

- spinal nerve
- lateral horns
- dorsal root
- white matter
- anterior horns
- gray commissures
- dorsal root ganglion
- dorsal/posterior horn
- anterior/ventral root
- central canal