

Coronal Brain Section #1

Label the drawing by writing the terms in the appropriate space.



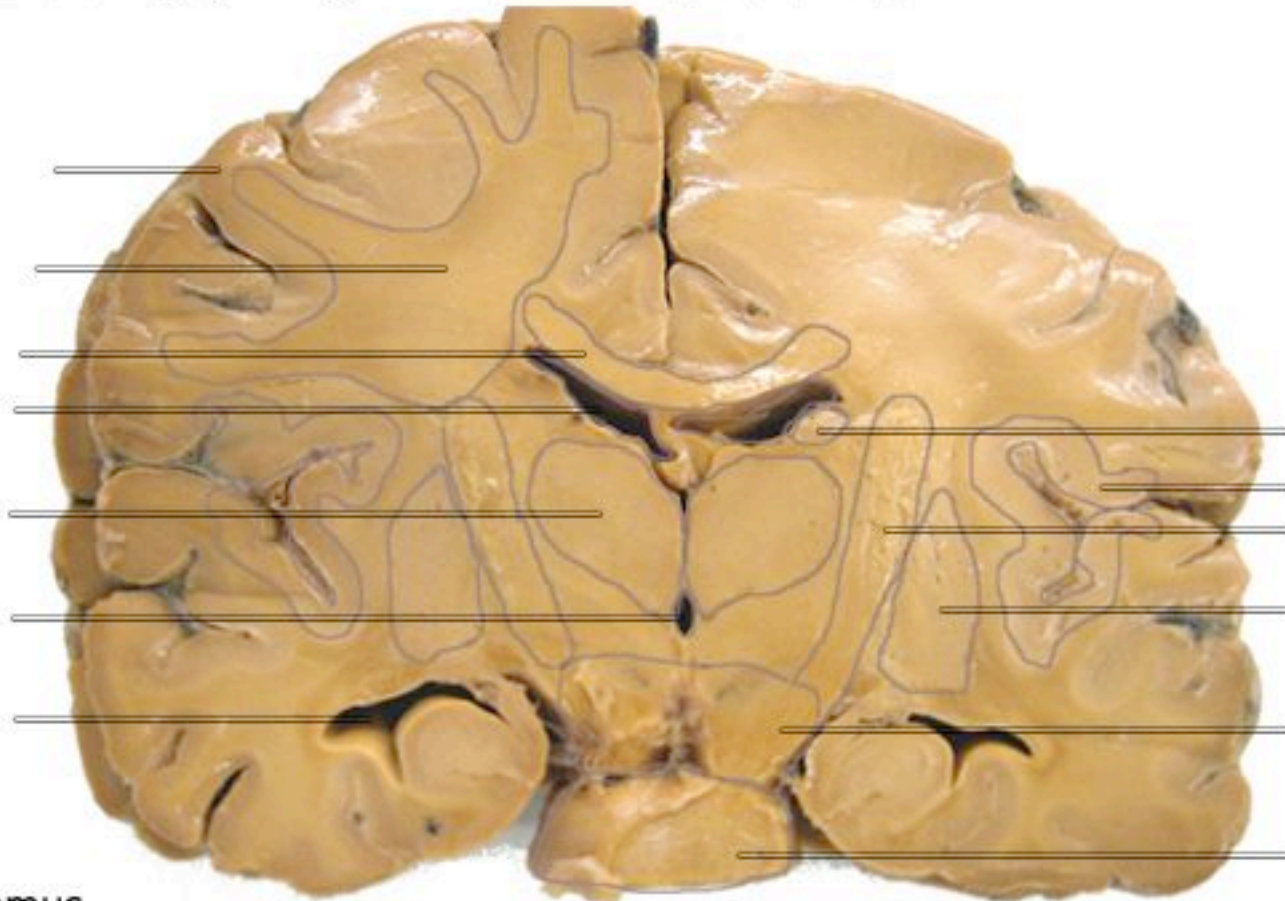

- thalamus
- pons
- insula
- cerebral cortex
- corona radiata
- lateral ventricle

- internal capsule
- basal nuclei
- mesencephalon
- third ventricle
- corpus callosum